



# Providing

## QUALITY DENTAL IMPLANT THERAPY

in the Kawartha's Since 2000



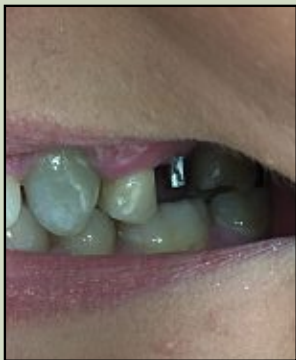

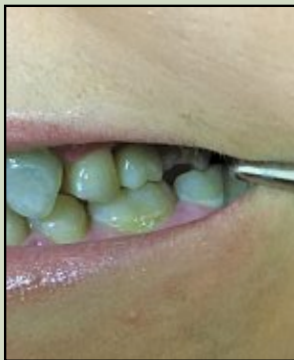

### **CASE COMPLETE IN 2018:**

**Problem:** patient fractured and lost upper left molar, could not chew as well as before after the removal of the tooth

**Solution:** patient chose one implant to support a post and a crown to replace the missing molar

**Result:** patient regained the ability to chew well on the left side



4 Russell St. E., Lindsay | [info@drvictorsun.com](mailto:info@drvictorsun.com)  
[www.drvictorsun.com](http://www.drvictorsun.com) | 705-324-0050

